



CFEH Facebook Case #65

A 56 year old Asian male was referred to CFEH for a macular assessment. General health is good and unaided acuities are 6/6 OD and 6/7.5 OS. The right eye has an epiretinal membrane, but what has caused the unusual circular appearance in this image? The left eye did not have this appearance.



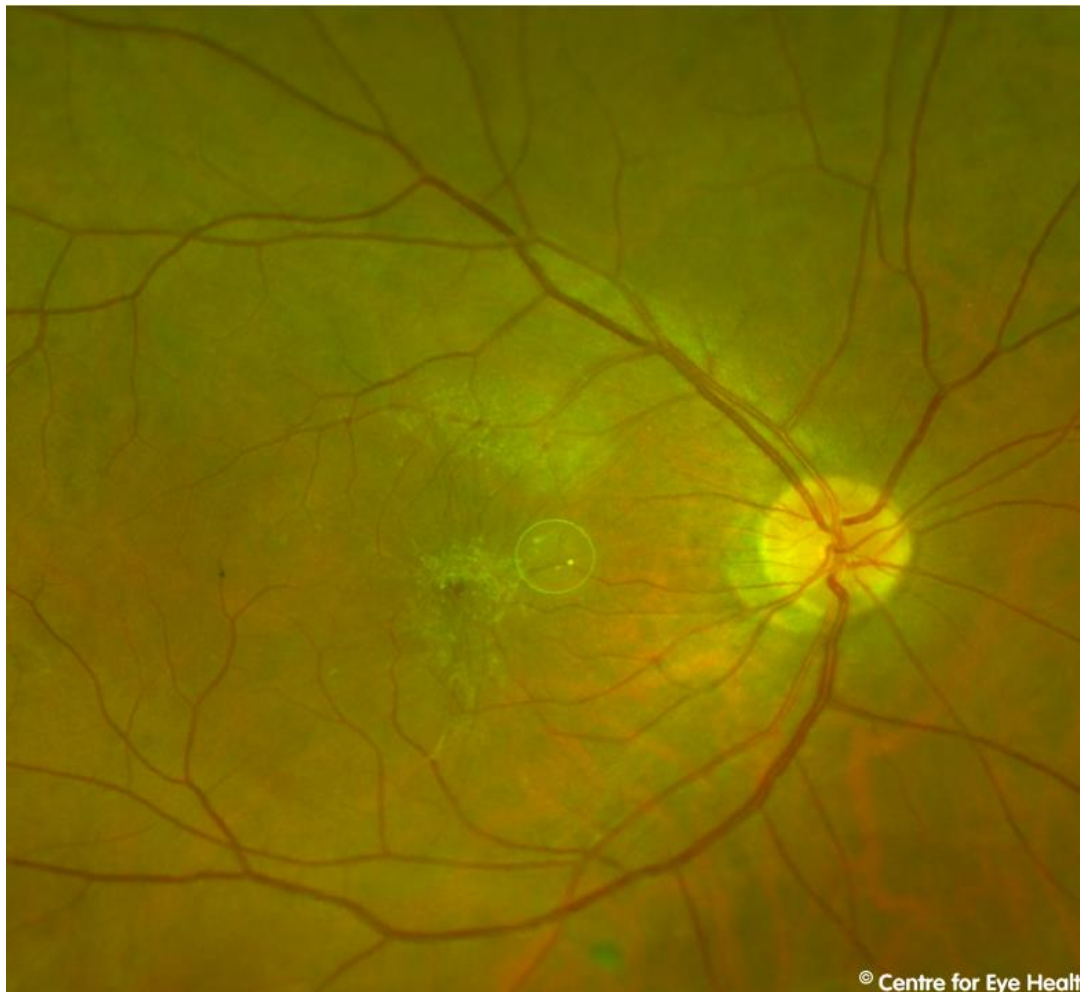

© Centre for Eye Health

Proudly brought to you by
LEARNING BY VISION



Centre for Eye Health



Optometry
NEW SOUTH WALES
AUSTRALIAN CAPITAL TERRITORY

Proudly brought to you by

LEARNING FOR VISION



Centre for Eye Health



Optometry

NEW SOUTH WALES
AUSTRALIAN CAPITAL TERRITORY

ANSWER

An artefact induced by a posterior chamber IOL implanted following recent monocular cataract surgery.